ELSEVIER

Contents lists available at ScienceDirect

Annals of Diagnostic Pathology

journal homepage: www.elsevier.com/locate/anndiagpath

Original Contributions

Localization of TNF alpha in ileocolonic biopsies of patients with inflammatory bowel disease

Vincenzo Villanacci^{a,*}, Moris Cadei^a, Francesco Lanzarotto^b, Chiara Ricci^b, Elisabetta Antonelli^c, Rosanna Cannatelli^b, Tiziana Gulotta^a, Lucia Fontana^a, Valentina Pasquali^a, Sandra Sigala^d, Tiziana Salviato^e, Riccardo Nascimbeni^f, Gabrio Bassotti^g

^a Pathology Section, Department of Molecular and Translational Medicine, Spedali Civili and University of Brescia, Italy

^b Gastroenterology Section, 1st Medical Clinic, Spedali Civili and University of Brescia, Italy

^c Gastroenterology Unit, Perugia General Hospital, Italy

^d Pharmacology Section, University of Brescia, Italy

^e Department of Pathology, University of Trieste School of Medicine, Trieste, Italy

^f Department of Surgery, University of Brescia, Italy

^g Gastroenterology and Hepatology Section, Department of Medicine, University of Perugia School of Medicine, Perugia, Italy

ARTICLE INFO

Keywords:

Colon
Crohn's disease
Histology
Inflammatory bowel diseases
Plasma cells
TNF α
Ulcerative colitis

ABSTRACT

Background: Although antitumor necrosis factor alfa (TNF α) agents are widely used to treat patients with inflammatory bowel diseases (IBD) - both Crohn's disease (CD) and ulcerative colitis (UC) - there is still some uncertainty in the cell type expressing TNF α in human ileo-colonic segments.

Aims: We investigated the immunohistochemical (IHC) expression of TNF α in the ileo-colonic segments of patients with both active CD and UC, to establish its anatomic and cellular localization in the inflamed sites. Our aim was to identify patients potentially resistant to anti TNF α agents.

Patients and methods: Ileo-colonic slides of complete histological mapping of patients with CD and UC before any treatment was started were obtained, and serial sections assessed for TNF α expression, together with IHC markers for lymphocytes, macrophages, and plasma cells.

Results: TNF α was expressed in almost all inflamed segments of IBD patients, albeit with different strength, and was present, in addition to lymphocytes and, to a lesser extent, to macrophages, in plasma cells, where it had a strong positivity, as also demonstrated by colocalization of specific IHC staining. The expression of TNF α was mostly focal in CD patients and more diffuse in UC patients, likely due to the different patterns of inflammation (transmural and mucosal) of the two entities.

Conclusions: In IBD, TNF α is strongly expressed also in plasma cells, and it is easily evidenced by conventional IHC techniques. It remains to be established whether this observation might be useful in future to establish in routine biopsy samples whether patients may be responsive to treatments toward this cytokine.

1. Introduction

Antitumor necrosis factor alfa (TNF α) agents have been shown to be able to change the clinical course of inflammatory bowel diseases (IBD), and are used to treat patients with Crohn's disease (CD) and ulcerative colitis (UC) [1], even those refractory to conventional treatments [2-5]. The rationale underlying this approach is the fact that TNF α is a major pro-inflammatory cytokine playing a paramount role in the pathophysiology of IBD [6], and that blocking its inflammatory pathway leads to an effective control of the disease [7].

A recent study demonstrated that molecular imaging with

fluorescent anti-TNF α antibodies might predict a therapeutic response to biological treatment in CD [8], allowing a more targeted personalized intervention. However, this study had practical limitations in that it was carried out only in inflamed areas with expensive and not widely available endoscopic techniques (i.e., confocal laser endomicroscopy), and it involved the use of fluorescent monoclonal antibodies in humans, a use currently restricted by regulatory authorities [8].

An interesting aspect is that there is still some uncertainty in the cell type expressing TNF α in human ileo-colonic segments. Although TNF is usually not detectable in normal tissues, elevated tissue levels are found in inflammatory conditions, with the main source being cells of the

* Corresponding author at: Institute of Pathology, Spedali Civili di Brescia, Piazza Spedali Civili, 1, 25100 Brescia, Italy.

E-mail address: villanac@alice.it (V. Villanacci).

monocyte/macrophage lineage [9]. However, concerning IBD equivocal results have been reported by various authors, describing TNF α expression in macrophages [10], macrophages and CD+ cells [11], and CD14+ macrophages and CD4+ T lymphocytes [8]. Thus, the exact cellular localization of TNF α still remains an unresolved issue; in addition, this factor may also be expressed by plasma cells in conditions characterized by chronic inflammation [12].

In the present study, by a complete biopsy mapping we aimed at assessing the immunohistochemical (IHC) expression of TNF α in the ileo-colonic segments of patients with both active CD and UC, to establish its anatomic distribution and cellular localization in the inflamed sites. We feel these data could add valuable information on how to potentially individuate patients resistant to biologic therapies with anti TNF α agents and, hopefully, to individuate more targeted therapeutic approaches.

2. Patients

Patients with CD and UC were recruited in the period January 2015–January 2017 at the Gastroenterology Section of Spedali Civili and University of Brescia. Inclusion criteria were: 1) naïve patients (i.e., patients with a first diagnosis of IBD and no previous treatments) aged 18–65 yrs; 2) availability of clinical data; 3) availability of colonoscopy with ileoscopy before treatment was started; 4) complete histological mapping (at least two biopsy samples taken from each anatomical site from the terminal ileum to the rectum, correctly oriented on acetate cellulose filters). Biopsy samples from these patients were retrieved from the archive of Pathology of Spedali Civili and University of Brescia and processed as described below.

3. Methods

Serial sections from each anatomical segments were obtained from all patients; the first was stained with H&E and the subsequent ones processed for IHC evaluation (see below).

Staining for IHC was carried out automatically by means of Leica Bond Max™ technology. Firstly, sections were stained with CD3 (Thermo Fisher Scientific, Waltham, MA, USA, dilution 1:100), a pan-T lymphocyte marker, and CD68 (Leica Microsystems, Buccinasco, Italy, dilution 1:400), to evaluate macrophages. Samples were incubated with EDTA for 15 min to achieve antigen retrieval. Then, a mouse anti-TNF α antibody (Thermo Fisher Scientific, working dilution 1:50) was used as primary antibody, while the staining was obtained through a DAB-based revelation system. Moreover, antibodies toward κ and λ chains (kappa and lambda probes, Leica Microsystems) were tested to confirm the presence and distribution of plasma cells. To further confirm the presence of TNF α in plasma cells, additional sections were assessed for co-localization by means of a double immunostaining for plasma cells with MUM1 (Dako, Santa Clara, CA, USA, dilution 1:80), since the anti-TNF α antibody stains the cytoplasm and MUM1 the nuclei.

4. Data analysis

Patients with IBD were phenotypically defined according to the Montreal classification [13]. The histological diagnosis and the disease activity were formulated on H&E sections by an experienced pathologist, according to a standard method [14], and judged to be moderate to severe in all patients.

The number of plasma cells (MUM1 positive), macrophages (CD68 positive) and lymphocytes (CD3 positive) for each segment (and expressed as median [95%CI]) was calculated by counting five optical fields at 40 \times for each of the two biopsy samples obtained in that segment. To establish the localization of anti-TNF α positive cells, sequential sections stained with H&E, CD3, CD68, κ and λ chains, and anti-TNF α were assessed at 40 \times magnification and the percentage of TNF α was calculated.

Table 1

Demographic and phenotypic (according to Montreal classification) features of IBD patients under investigation.

	UC	CD
Gender (male/female)	12/5	10/8
Age, yrs (mean, range)	40 (24–75)	39 (19–69)
Disease localization (number)	Proctitis (3) Left-sided (11) Pancolitis (3)	Ileal (5) Colonic (1) Ileo-colonic (12)
Disease activity	Moderate (15) Severe (2)	non-stricturing, non-penetrating (11) stricturing (5) Penetrating (2)

Table 2

Median [95%CI] number of PC, M, and L in the different segments of CD patients; the parentheses show the percentage of TNF α positive cells in these cell populations.

	I	C-A	T	D	S	R
PC	21.5 [19–25] (77)	21.5 [18.4–26.4] (81)	21 [16–24] (77)	21.5 [16–24] (75)	19 [15–23] (80)	17 [14–21] (75)
M	10.5 [7–13.4] (73)	11.5 [8.4–16] (74)	12 [8.4–18] (75)	14 [10.4–17] (78)	12 [7.4–17] (78)	7 [5.4–18] (78)
L	41* [38–48] (84)	29 [25–39] (87)	33 [29–39.5] (82)	37 [26–45] (82)	27 [19.5–38] (81)	25 [21.5–33.7] (77)

Abbreviations: I = ileum; C-A = cecum-ascending; T = transverse; D = descending; S = sigmoid; R = rectum; PC = plasma cells; M = macrophages; L = lymphocytes.

* $p = 0.003$ vs R.

Table 3

Median [95%CI] number of PC, M, and L in the different segments of UC patients; the parentheses show the percentage of TNF α positive cells in these cell populations.

	I	C-A	T	D	S	R
PC	23 [17–29] (87)	25 [18.5–43] (86)	26 [20–41] (85)	24.5 [19–43] (86)	42 [35–48] (87)	43 [42–49] (86)
M	6 [2–13] (79)	7 [5–10.5] (78)	9* [4.5–12] (82)	7.5 [6–9] (77)	10 [7–14] (84)	12 [8–15] (84)
L	31.5 [15–48] (82)	33 [25.5–47] (85)	39 [28.5–53] (75)	37 [32–51] (85)	49 [42–50] (85)	51 [47–54] (81)

Abbreviations: I = ileum; C-A = cecum-ascending; T = transverse; D = descending; S = sigmoid; R = rectum; PC = plasma cells; M = macrophages; L = lymphocytes.

* $p = 0.018$ vs R.

Concerning IHC quantification of TNF α positivity, a determined anatomical segment was considered as positive when examination of at least five optical fields for each of the two biopsy samples obtained in that segment constantly yielded an arbitrary cut-off value of 30 or more stained cells per microscopic field at a magnification of 40. This arbitrary cut-off was based on that proposed by Atreya et al. [8], but we set a higher value for strong positivity (30 cells/field instead of 20). However, depending on whether CD or UC patients were examined, this positivity could be focal (especially CD) or diffuse (especially UC).

5. Statistical analysis

Differences in cell numbers and the percentages between the various anatomical segments for each cell type investigated were assessed by

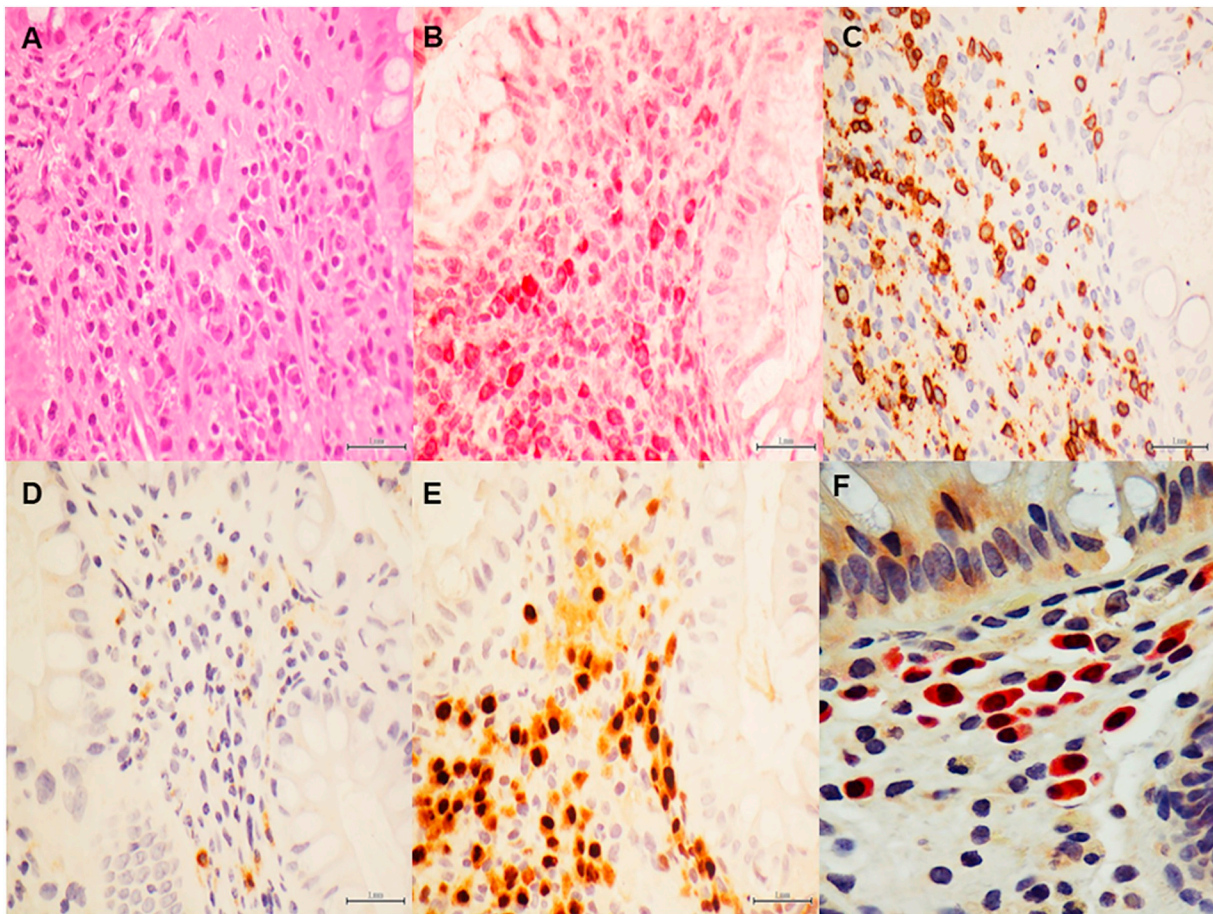

Fig. 1. Sequential sections of a UC patient showing the conventional H&E staining (A) and the positivity for TNF (B), CD3 (C), CD68 (D), MUM1 (E), and double immunostain for MUM1 (brown color in the nuclei) and TNF α (red color in the cytoplasm) (F). Original magnification $\times 40$. (For interpretation of the references to this figure legend, the reader is referred to the web version of this article.)

means of the two-tailed analysis of variance (ANOVA) for repeated measures, with Bonferroni correction. Values of $p < 0.05$ were chosen to reject the null hypothesis.

6. Ethical considerations

Ethical approval for the study was granted by the IRB of Spedali Civili and University of Brescia; informed consent was obtained from all patients.

7. Results

Table 1 shows demographic and phenotypic features of the IBD patients included in the study (18 patients with CD and 17 with UC). Tables 2 and 3 show the median number of each cell type in the various anatomical segments for both CD and UC patients, together with the percentage of TNF α positive cells within each group. Statistical analysis did not show significant differences in the number of each cell type between the various anatomical segments of CD and UC patients, except for the higher number of ileal vs rectal lymphocytes ($p = 0.003$) in CD patients and the lower number of monocytes in the transverse colon vs rectum ($p = 0.018$) in UC patients. The morphological analysis of sequential colonic histological sections showed that TNF α positivity was found within plasma cells, lymphocytes and, to a lesser extent, macrophages (Figs. 1 and 2). Concerning plasma cells, this observation was also strengthened by IHC results obtained with the co-localization of the plasma cell biomarker MUM1 with TNF α (Fig. 1). No statistical differences were however found in the percentage of TNF α positive

cells for each cell subtype in the various anatomical segments, although there was a trend toward a lesser expression in macrophages (Tables 2 and 3).

Immunohistochemical quantification is summarized in Table 4. As expected, there was a strong association between the grade of inflammation and the TNF α positivity. All CD patients displayed a focal positivity in the inflamed anatomic segments, whereas a diffuse positivity was found in at least one anatomical segment in 9/18 (50%) patients. In 7 of these patients the diffuse positivity was present in more than one segment. All UC patients also displayed focal positivity in the inflamed anatomic segments (Fig. 3 A); a diffuse positivity (Fig. 3 B) was present in at least one anatomical segment in 16/17 (94%) patients. This positivity had a more homogeneous anatomical distribution, and it was concentrated in the distal, more inflamed segments, in 14 of these patients.

8. Discussion

Although TNF α represents a key factor in the pathogenesis of IBD, about 30% of patients display a primary non-response (i.e., they do not show improvement after induction therapy), and a further 20%/year show a secondary non-response (i.e., loss of response in the time course) [15–18].

On this basis, the identification of predictive biomarkers to establish whether a patient will be responding to anti-TNF α agents is intuitive and is still an unresolved need. In fact, a biomarker of TNF α sensitivity would avoid unnecessary exposure of the patient to the drug and to its side effects, that sometimes may be serious [19,20], while reducing

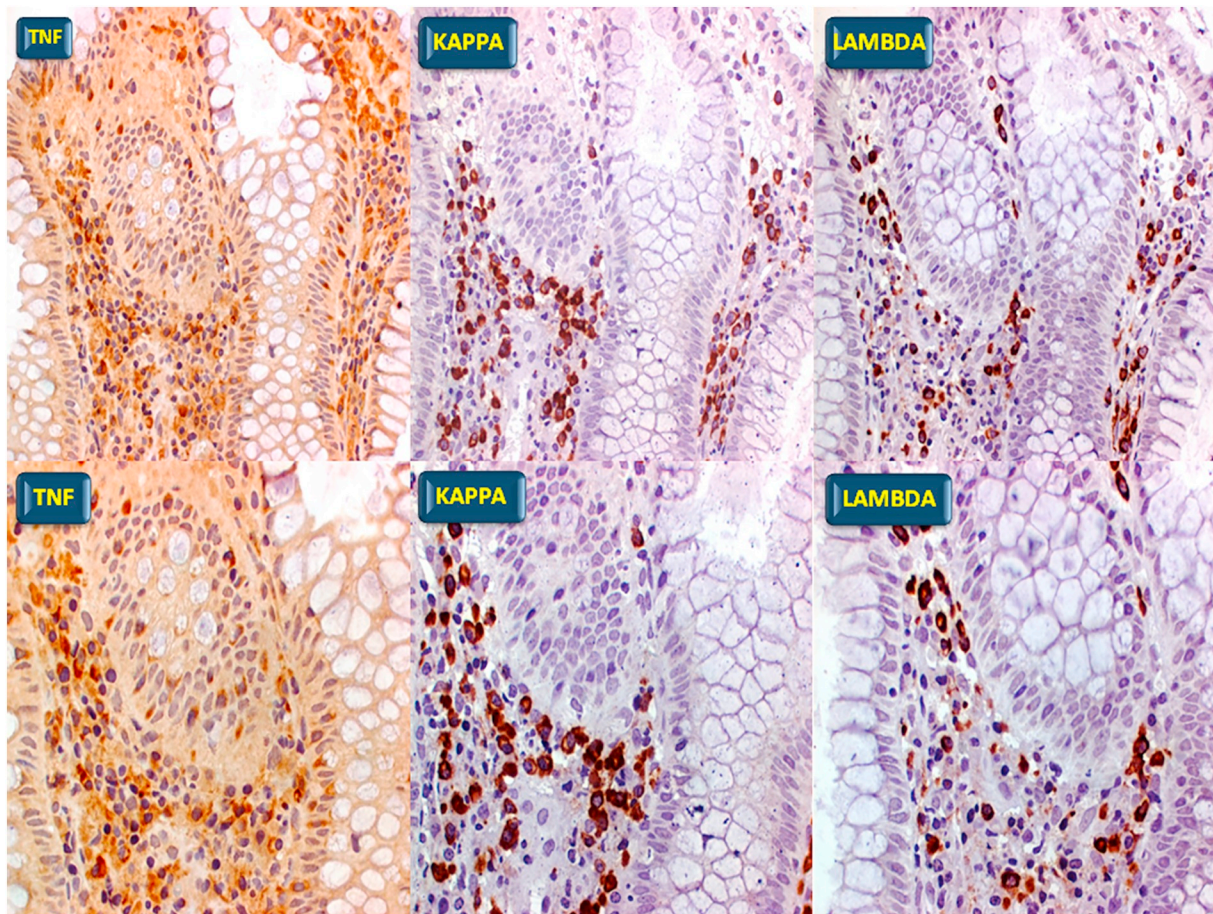

Fig. 2. Comparison between TNF α and kappa-lambda immunostains reveals the cellular expression of TNF α in plasma cells. Original magnification, $\times 40$.

Table 4
TNF α positivity in ulcerative colitis (UC) and Crohn's disease (CD).

	UC no activity	UC < 30	UC > 30	CD < 30	CD > 30
I	13	4	0	15	3
C-A	10	5	2	13	5
T	7	6	4	13	5
D	3	8	6	13	5
S	0	4	13	16	2
R	0	1	16	18	0

< 30 = less than 30 positive cells.

> 30 = more than 30 positive cells.

Abbreviations: I = ileum; C-A = cecum-ascending; T = transverse; D = descending; S = sigmoid; R = rectum.

spending as well. Unfortunately, apart from the demonstration that patients with high blood levels of C reactive protein respond better to anti-TNF α agents [21], no other biomarkers are available in the daily routine. The proposed apoptotic index to predict response to infliximab [22], although interesting, seems relatively complex and must be still validated in large prospective trials. Thus, the identification of patients that will respond to anti-TNF α agents remains a major clinical challenge. In addition, there is the need to better understand the role of TNF α in these conditions, especially at the inflamed intestinal segments level, to establish why different therapeutic responses are observed in different subjects. Unfortunately, studies addressing this issue are scarce. A previous study in UC patients employing IHC techniques showed that TNF α expression correlates to the degree of colonic inflammation [11], and that tissue levels of TNF α may predict response to infliximab treatment [23]. A more recent study in patients with CD suggests that the high expression of TNF α in the inflamed ileo-colic

tissues of the patients might predict the response to biological agents [8]. However, these studies were carried out with techniques scarcely applicable to real-life conditions, and thereby limited to an experimental setting.

Our results, obtained by means of conventional techniques easy available in most Pathology Units, show that in actively inflamed, moderate to severe IBD (both CD and UC) patients, TNF α positivity was constantly and selectively detected in the mucosa of the affected segments, although with a different intensity of expression. This, once again, stresses the importance of this cytokine in the pathogenesis of these entities [6] and it remarks its important role as a therapeutic target [7]. However, although the mucosal samples were obtained in patients' naïve from any therapy, we observed that CD patients displayed a quite heterogeneous pattern of TNF α expression in the inflamed areas, with a prevalence of focal expression, whereas diffuse expression was more consistent and homogeneous in UC patients, especially in the distal colonic segments. This observation likely reflects the pathophysiologic differences between the two conditions, CD displaying a patchy and transmural inflammatory state, while a predominant mucosal and continuous inflammation can be detected in UC [24]. Concerning the cellular localization of TNF α , conflicting results are present in literature [9–12]. In this study, we demonstrated that TNF α positivity, in addition to be present in lymphocytes and, to a lesser extent, in macrophages, was also strongly and diffusely localized within plasma cells. This positivity was documented by the use of κ and λ probes and, especially by the co-localization of MUM1, a marker mostly expressed in plasma cells and in 1–5% of T lymphocytes [25]. We would like to underline this point, since previous studies (carried out without the use of serial sections or double antibody co-localization) have yielded equivocal results, describing TNF α expression in

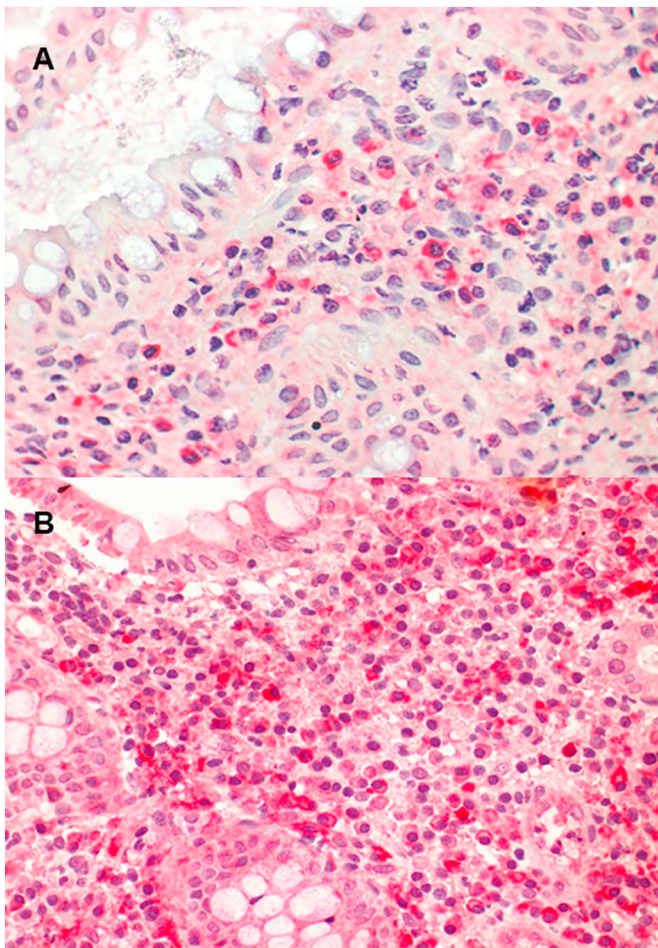

Fig. 3. Different expression of TNF α : A, focal positivity; B, diffuse positivity. Original magnification: $\times 40$.

macrophages [10], macrophages and CD4+ cells [11,26], and CD14+ macrophages and CD4+ T lymphocytes [8].

To the best of our knowledge, plasma cells were never investigated before in this setting. Since TNF α may also be expressed by plasma cells in pathological conditions characterized by a chronic inflammation [12] our results might also have therapeutic implications, suggesting a new cellular target to be potentially addressed. Indeed, plasma cells in IBD likely play some important role, as shown by their precocious presence from the very early phases of these diseases [27,28]. In addition, these findings could explain the fact of the scarce efficacy of rituximab (anti CD20) in UC [29], as CD20 is downregulated during plasma cell differentiation [30].

Finally, extrapolating these observations to a clinical context, we feel that the results presented here might also have some practical implications. In fact, since colonoscopy with biopsy sampling has a pivotal role in the diagnosis and management of IBD patients [31], assessing the expression of TNF α in endoscopic biopsies at first diagnosis, together with a precise histological assessment, could potentially identify patients responding to anti-TNF α agents. This has been recently shown by Atreya and coworkers for CD patients [8]. Of course, due to the more frequent colonic localization of the inflammatory activity in UC, particularly in the distal segments, this approach could perhaps be more useful in these patients, as shown by preliminary data from our institutions (Villanacci V, Bassotti G, unpublished data). Thus, in theory it could be possible to avoid unnecessary therapeutic delays, and perhaps unnecessary costs, in IBD patients needing health benefits. Such hypothesis needs to be clinically tested, even because there is still no validated standardization of TNF α positivity, and studies addressing

these issues are under way, with the hope to offer a more targeted approach to these disabling conditions.

Conflict of interest statement

None declared.

Source of funding

University of Brescia, Italy, local grants.

References

- [1] Chang S, Hanauer S. Optimizing pharmacologic management of inflammatory bowel disease. *Expert Rev Clin Pharmacol* 2017;10:595–607.
- [2] Hanauer SB, Feagan BG, Lichtenstein GR, Mayer LF, Schreiber S, Colombel JF, et al. Maintenance infliximab for Crohn's disease: the ACCENT I randomised trial. *Lancet* 2002;359:1541–9.
- [3] Rutgeerts P, Sandborn WJ, Feagan BG, Reinisch W, Olson A, Johanns J, et al. Infliximab for induction and maintenance therapy for ulcerative colitis. *N Engl J Med* 2005;353:2462–76. (Erratum in: *N Engl J Med* 2006, 354:2200).
- [4] Peters CP, Eshuis EJ, Toxopeus FM, Hellemons ME, Jansen JM, D'Haens GR, et al. Adalimumab for Crohn's disease: long-term sustained benefit in a population-based cohort of 438 patients. *J Crohns Colitis* 2014;8:866–75.
- [5] García-Bosch O, Gisbert JP, Cañas-Ventura A, Merino O, Cabriada JL, García-Sánchez V, et al. Observational study on the efficacy of adalimumab for the treatment of ulcerative colitis and predictors of outcome. *J Crohns Colitis* 2013;7:717–22.
- [6] Khor B, Gardet A, Xavier RJ. Genetics and pathogenesis of inflammatory bowel disease. *Nature* 2011;474:307–17.
- [7] Neurath MF. Cytokines in inflammatory bowel disease. *Nat Rev Immunol* 2014;14:329–42.
- [8] Atreya R, Neumann H, Neufert C, Waldner MJ, Billmeier U, Zopf Y, et al. In vivo imaging using fluorescent antibodies to tumor necrosis factor predicts therapeutic response in Crohn's disease. *Nat Med* 2014;20:313–8.
- [9] Bradley JR. TNF-mediated inflammatory disease. *J Pathol* 2008;214:149–60.
- [10] MacDonald TT, Hutchings P, Choy MY, Murch S, Cooke A. Tumour necrosis factor- α and interferon- γ production measured at the single cell level in normal and inflamed human intestine. *Clin Exp Immunol* 1990;81:301–5.
- [11] Olsen T, Goll R, Cui G, Husebekk A, Vonen B, Birketvedt GS, et al. Tissue levels of tumor necrosis factor- α correlates with grade of inflammation in untreated ulcerative colitis. *Scand J Gastroenterol* 2007;42:1312–20.
- [12] Di Girolamo N, Visvanathan K, Lloyd A, Wakefield D. Expression of TNF- α by human plasma cells in chronic inflammation. *J Leukoc Biol* 1997;61:667–78.
- [13] Satsangi J, Silverberg MS, Vermeire S, Colombel JF. The Montreal classification of inflammatory bowel disease: controversies, consensus, and implications. *Gut* 2006;55:749–53.
- [14] Villanacci V, Antonelli E, Lanzarotto F, Bozzola A, Cadei M, Bassotti G. Usefulness of different pathological scores to assess healing of the mucosa in inflammatory bowel diseases: a real life study. *Sci Rep* 2017;7:6839.
- [15] Danese S, Vuitton L, Peyrin-Biroulet L. Biologic agents for IBD: practical insights. *Nat Rev Gastroenterol Hepatol* 2015;12:537–45.
- [16] Pouillon L, Bossuyt P, Peyrin-Biroulet L. Considerations, challenges and future of anti-TNF therapy in treating inflammatory bowel disease. *Expert Opin Biol Ther* 2016;16:1277–90.
- [17] Lehtola E, Haapamäki J, Färkkilä MA. Outcome of inflammatory bowel disease patients treated with TNF- α inhibitors: two-year follow-up. *Scand J Gastroenterol* 2016;51:1476–81.
- [18] Argollo M, Fiorino G, Hindryckx P, Peyrin-Biroulet L, Danese S. Novel therapeutic targets for inflammatory bowel disease. *J Autoimmun* 2017;85:103–16.
- [19] Lopetuso LR, Gerardi V, Papa V, Scaldaferrri F, Rapaccini GL, Gasbarrini A, et al. Can we predict the efficacy of anti-TNF- α agents? *Int J Mol Sci* 2017;18:1973.
- [20] Hindryckx P, Novak G, Bonovas S, Peyrin-Biroulet L, Danese S. Infection risk with biologic therapy in patients with inflammatory bowel disease. *Clin Pharmacol Ther* 2017;102:633–41.
- [21] Vermeire S, Van Assche G, Rutgeerts P. C-reactive protein as a marker for inflammatory bowel disease. *Inflamm Bowel Dis* 2004;10:661–5.
- [22] Hlavaty T, Ferrante M, Henckaerts L, Pierik M, Rutgeerts P, Vermeire S. Predictive model for the outcome of infliximab therapy in Crohn's disease based on apoptotic pharmacogenetic index and clinical predictors. *Inflamm Bowel Dis* 2007;13:372–9.
- [23] Olsen T, Rismo R, Gundersen MD, Paulssen EJ, Johnsen K, Kvamme JM, et al. Normalization of mucosal tumor necrosis factor- α : a new criterion for discontinuing infliximab therapy in ulcerative colitis. *Cytokine* 2016;79:90–5.
- [24] Feakins RM. Ulcerative colitis or Crohn's disease? Pitfalls and problems. *Histopathology* 2014;64:317–35.
- [25] Falini B, Fizzotti M, Pucciarini A, Bigerna B, Marafioti T, Gambacorta M, et al. Stein H. A monoclonal antibody (MUM1p) detects expression of the MUM1/IRF4 protein in a subset of germinal center B cells, plasma cells, and activated T cells. *Blood* 2000;95:2084–92. (Erratum in: *Blood* 2013, 122:2523).
- [26] Kamada N, Hisamatsu T, Okamoto S, Chinen H, Kobayashi T, Sato T, et al. Unique CD14 intestinal macrophages contribute to the pathogenesis of Crohn disease via IL-23/IFN- γ axis. *J Clin Invest* 2008;118:2269–80.

- [27] Villanacci V, Antonelli E, Reboldi G, Salemme M, Casella G, Bassotti G. Endoscopic biopsy samples of naïve “colitides” patients: role of basal plasmacytosis. *J Crohns Colitis* 2014;8:1438–43.
- [28] Canavese G, Villanacci V, Antonelli E, Cadei M, Sapino A, Rocca R, et al. Eosinophilia-associated basal plasmacytosis: an early and sensitive histologic feature of inflammatory bowel disease. *APMIS* 2017;125:179–83.
- [29] Leiper K, Martin K, Ellis A, Subramanian S, Watson AJ, Christmas SE, et al. Randomised placebo-controlled trial of rituximab (anti-CD20) in active ulcerative colitis. *Gut* 2011;60:1520–6.
- [30] Tomita A. Genetic and epigenetic modulation of CD20 expression in B-cell malignancies: molecular mechanisms and significance to rituximab resistance. *J Clin Exp Hematop* 2016;56:89–99.
- [31] Moran CP, Neary B, Doherty GA. Endoscopic evaluation in diagnosis and management of inflammatory bowel disease. *World J Gastrointest Endosc* 2016;8:723–32.